

Case Study: Electric burn, right hand

Description

Age of patient	53
Gender	male
Ethiology	electric burn, right hand
Indication	mixed burns of degree 2a/b
Therapy	SUPRATHEL®



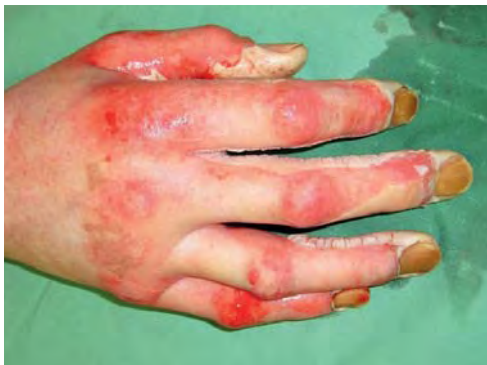

» Day 1, debridement



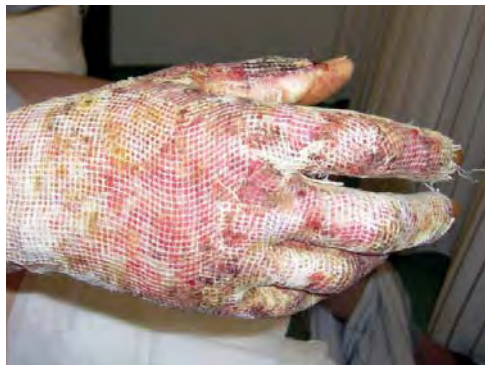

» Day 6, **SUPRATHEL®** *in situ*



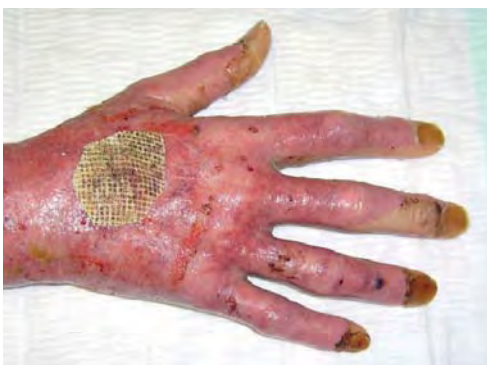

» Day 21, nearly complete epithelization



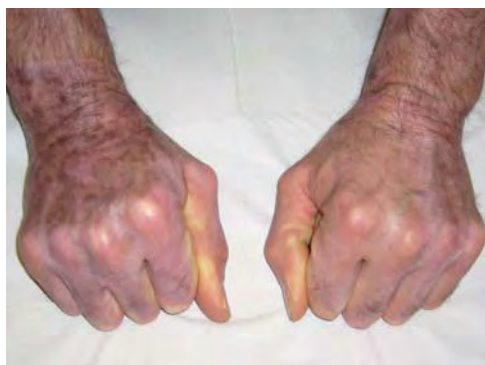

» 8 months after trauma

Hospital for Trauma Surgery – Burn Center, Marienhospital Stuttgart/Germany, Dr. med. Christian Uhlig

SUPRATHEL®

Effective. Efficient. Reliable.