

CASE STUDIES

Case Study:

TEN (Toxic Epidermal Necrolysis)/Lyell-Syndrom

Description

Age of patient	48
Gender	female
Ethiology	TEN (Toxic Epidermal Necrolysis, Stevens Johnson Syndrom)
Indication	skin lesions degree 2a, 80% BSA, patient in very serious cond.
Therapy	SUPRATHEL®



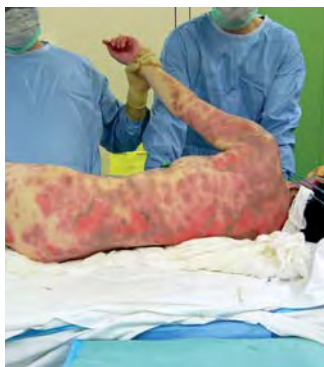

» Day of OP after debridement, TBSA 80%, 2a, 1 OP



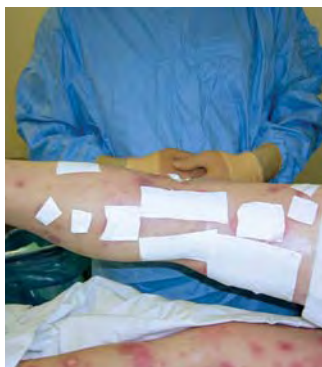

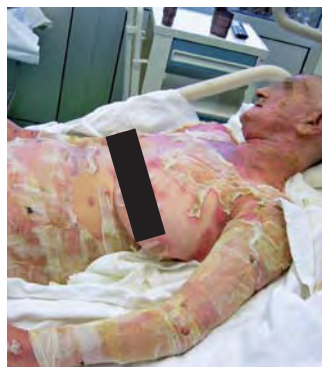

» 7 days after application



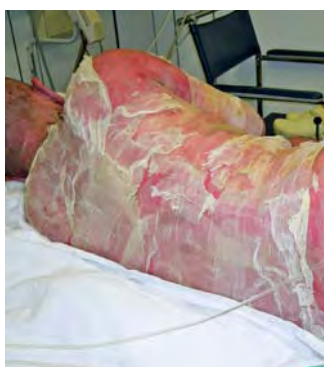

» 7 days after application



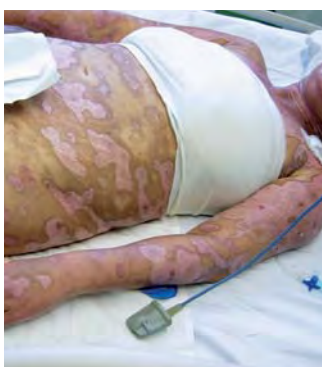

» After 4 weeks nearly complete epithelization



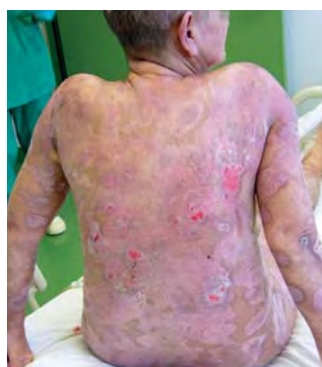

Hospital for Trauma Surgery – Burn Center, Marienhospital Stuttgart/Germany, Dr. med. Christian Uhlig